DRAWING 1

LATERAL WALL OF NASAL CAVITY



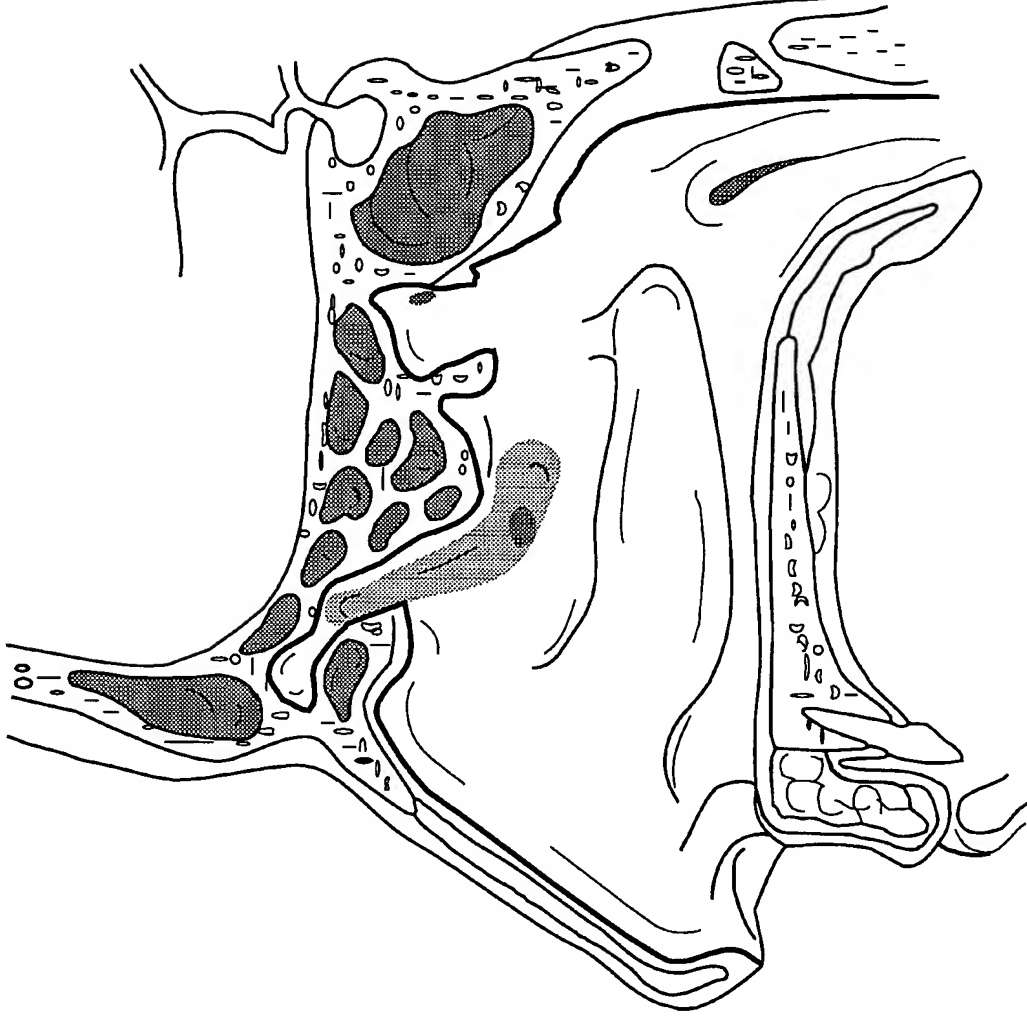

DRAWING 2

LATERAL VIEW OF HUMAN HEAD AND NECK



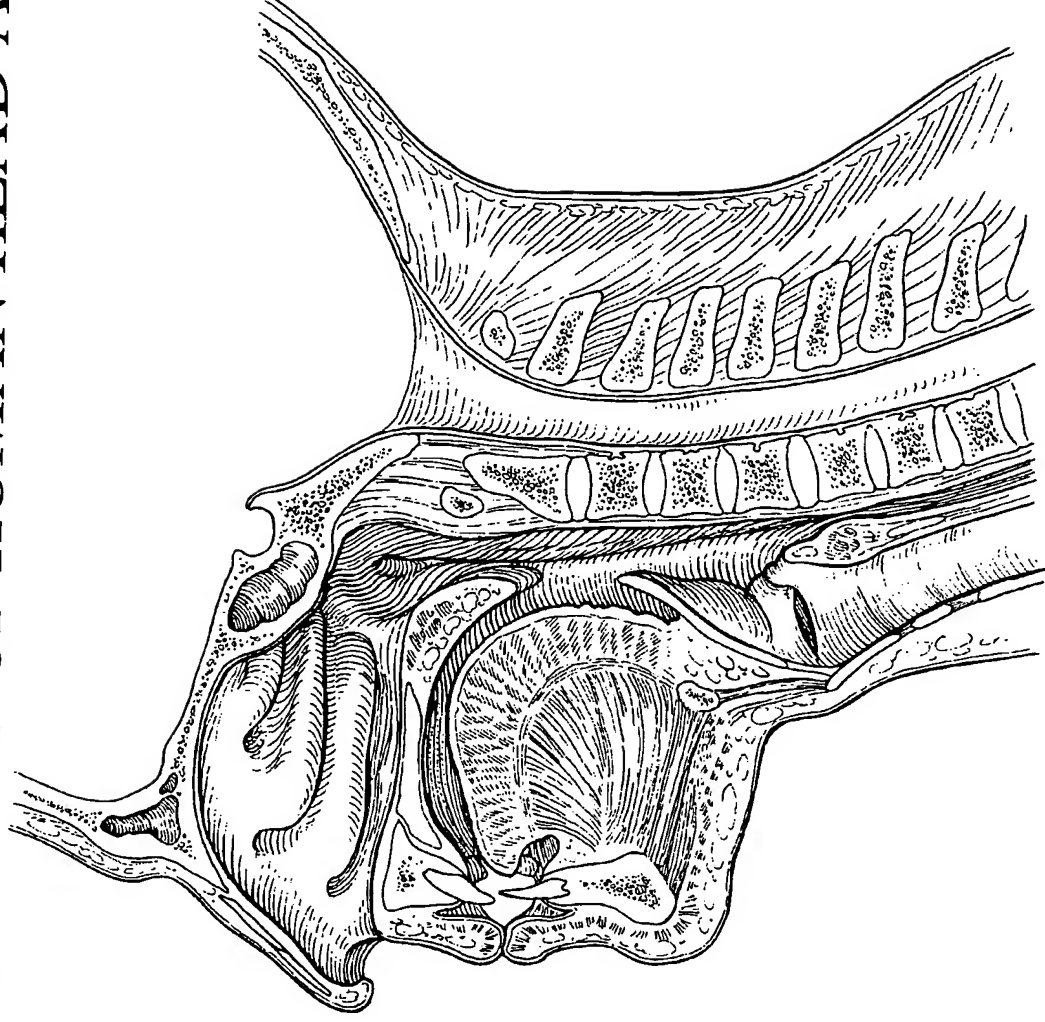

DRAWING 3
CROSS SECTIONAL VIEW: HUMAN EAR AND
AUDITORY TUBE LEADING TO SINUSES

